# Histological Changes in Testis of Wistar Albino Rats Following Formaldehyde Exposure by Inhalation

JEYANTHI C GNANADEEPAM¹, ANJANA THAMANAN SOWDAMMAN RAJAVEL², SRIVDHYA E ESWARAN³, PREETHI RAMYA THIAGARAJAN⁴

# **ABSTRACT**

**Introduction:** Formaldehyde use remains a crucial occupational hazard, especially for anatomists and pathologists and has long been suspected of causing adverse effects on reproductive organs.

**Aim:** To evaluate the histological changes in the testis of wistar albino rats following formaldehyde exposure through inhalation.

**Materials and Methods:** The toxic effects of formaldehyde were studied by an animal experimental study at the Department of Anatomy, Government Kilpauk Medical College, Chennai, India. The study was conducted on 20 wistar albino rats. The rats were divided into five groups of four rats each. The control Group I was not exposed to formaldehyde. The exposure Group II (E1a) and Group III (E1b) were exposed to 1.5 ppm of formaldehyde for seven (6 hours) and twelve (4 hours) weeks respectively. The Group IV (E2a) and Group V (E2b) were exposed to 3 ppm of formaldehyde for seven (6 hours) and twelve (4 hours) weeks respectively. At the end of exposure period, the testis were dissected and observed for gross and microscopic (using haematoxylin and eosin stain) changes.

**Results:** The control group showed normal architecture with no microscopic changes. On gross examination, there was a significant and progressive reduction in the total body weight and in testis length in the experiment groups compared to the control group with increasing concentration gradient. The groups E1a and E1b showed focal atrophy of seminiferous tubules resulting in architectural distortion with hypospermatogenesis and focal tubular necrosis. Peritubular fibrosis was also observed. The interstitial and sertoli cells appeared normal. The groups E2a and E2b showed features of absent spermatogenesis in addition to architectural distortion of seminiferous tubules. There was no tubular necrosis but increased peritubal fibrosis was present. Focal hyperplasia of interstitial cells and sertoli cell crowding were also observed.

**Conclusion:** Formaldehyde is a suspected toxicant affecting the reproductive organs. The present study confirmed the altered microscopic structure following formaldehyde exposure through inhalation. The increase in concentration gradient resulted in more damage.

Keywords: Atrophy, Necrosis, Rat testis, Seminiferous tubules, Spermatogenesis

# INTRODUCTION

The effect of occupational hazards on the reproductive system has been the primary focus of various research activities throughout the world. It has been noted that certain toxins produce hormonal alterations resulting in structural changes in reproductive organs [1]. The National Institute of Occupational Safety and Health (NIOSH) has identified certain harmful chemicals induced infertility (following occupational exposure), a potential area of research study [2].

Formaldehyde is an organic carbon compound commonly employed for embalming cadavers, preservation of biological specimens and as a disinfectant. Apart from being an occupational hazard, it is also a common source found indoors from unvented fuel burning appliances, kerosene heaters, baby shampoos, cosmetics and from pressed wood products [3,4]. The general population is exposed to minimal concentrations (0.1 mg/m<sup>3</sup>) of formaldehyde [5] in their everyday life.

It has been suspected of being a toxicant affecting the reproductive system, especially males [6]. The extent of damage varies especially depending on the rate of metabolism. Formaldehyde induces cytotoxicity in air passages, skin, liver and various other organs. The exposure of this compound through inhalation affects a wide range of population including medical professionals, laboratory technicians, and funeral home employees, students exposed to cadavers, cosmetologists and industrial workers [7]. Hence it is mandatory to evaluate the toxic effects of this compound on reproductive organs.

Journal of Clinical and Diagnostic Research. 2018 Jul, Vol-12(7): AC05-AC09

There are only a few studies done, to show the toxic effects of formaldehyde, in our country.

Chowdhury AR et al., discussed the effects of formaldehyde on rat testis following intra peritoneal injection of the compound [8]. The risks of a negative outcome on the organs may be modified by genetic variation in detoxification activities [9]. Hence the potential toxic effects of formaldehyde on testis were evaluated in rats under our tropical conditions. This is done by analysing the microscopic changes following formaldehyde exposure by inhalation in the present study.

#### MATERIALS AND METHODS

This animal experimental study was conducted at the Department of Anatomy, Government Kilpauk Medical College, Chennai after obtaining approval from Institutional Animal Ethics Committee (Reg. No–375/GO/ReBi/S/01/CPCSEA). The duration of the study was for three months from August 2016 till the end of October 2016. The animals required were provided by the Animal House at our institution. Twenty adult male rats-*Rattus norvegicus*, weighing 180+20 gm were used. They were maintained at standard laboratory conditions such as room temperature 25-30°C, light-dark cycle for 12 hours each with access to food and water ad libitum.

Animal grouping: The rats were divided into five groups of four each. The control group was not exposed to formaldehyde. The aqueous solution of formalin (37% of formaldehyde in water) that is commonly employed in embalming procedure and in the preservation of various viscera in the Department of Anatomy was used in this study. It contains 37 gm of formaldehyde in 100 mL of water (weight/volume).

**Study design:** The experiment groups were divided into E1a, E1b, E2a and E2b according to the level and duration of exposure to formaldehyde [Table/Fig-1]. One ppm equals 1 mg/kg. The conversion of weight by volume to Parts Per Million (ppm) was validated using the given formula [10].

Concentration (ppm)= $24.45 \times \text{Concentration (mg/m3)}$	
Molecular Weight	

S No.	Experiment group	Level of formaldehyde exposure	Total duration of exposure	Time of exposure in a day		
1.	E1a	1.5 ppm	7 weeks	6 hours		
2.	E1b	1.5 ppm	12 weeks	4 hours		
3.	E2a	3.0 ppm	7 weeks	6 hours		
4.	E2b	3.0 ppm	12 weeks	4 hours		
<b>[Table/Fig-1]:</b> Level and duration of formaldehyde exposure. In the exposure groups, the alphabet 'E' denotes experiment group, '1' represents 1.5 ppm of						

The molecular weight of formaldehyde is 30.03 grams per mole. In the present study, 5 mL of formalin solution was diluted in one liter of water.

#### 37% formalin=370 mg/mL.

5 mL of 37% formalin=1850 mg/mL.

5 mL dissolved in 1 L of water=1.85 mg/L or 1.85 mg/m<sup>3</sup>.

Using the conversion formula=24.45×1.85/30.03 equals 1.5 ppm.

Hence, 5 mL of formalin solution dissolved in 1 L of water is used for 1.5 ppm exposure groups (E1a, E1b) and 10 mL of the same was used for 3 ppm exposure groups (E2a, E2b). Alternately, Kaden DA et al., [11] had directly given the conversion factors as 1 mg/m<sup>3</sup> equals 0.814 ppm [11]. Hence, 1.85 mg/m<sup>3</sup> equals 1.505 ppm.

**Formalin treatment procedure:** The experiment group animals were placed in standard cages of 38×20×18 cm size (four animals per cage). The solution was placed in a plastic container with holes in it and kept at the corner of cages. The exposure was carried out in a closed chamber of 55×36×34 cm size. The chamber was modified with openings for light and ventilation at different levels. The longer duration of exposure in a day was because the half-life for the metabolism of formaldehyde to formic acid is about one hour [11] and it is absorbed rapidly in rodents [12,13]. Hence, observed the changes as a result of increased exposure time in a day.

**Follow-up procedure:** At the end of intended exposure period, the rats were euthanised by administering over dose of chloroform. On cessation of respiration, transcardiac perfusion of 10% formal saline was performed. The testes were dissected from the surrounding structures, observed for gross morphological changes, weighed, measured and fixed in freshly prepared 10% formalin.

**Tissue processing:** Following fixation in 10% formalin for 24 hours, tissue processing steps like dehydration, clearing, paraffin embedding and serial cut sections in a rotary microtome (6  $\mu$ m) was done. Then they were stained using haematoxylin and eosin stains for microscopic evaluation.

#### STATISTICAL ANALYSIS

Data were entered in Microsoft excel spreadsheets. One-way ANOVA with Tukey's post-hoc test and Unpaired t-test was used for comparison between groups. This was done using GraphPad Instat version 3.1 for windows (GraphPad Software, San Diego, California, USA). The p-value less than 0.05 were considered statistically significant. The values measured were expressed as mean±standard deviation.

#### RESULTS

The testis was observed for any morphological changes between the control and the experiment group. The total body weight in the control group was 195 $\pm$ 6.37 gm. There was a significant reduction in the total body weight of experiment group rats which measured 157 $\pm$ 3.71 gm (p<0.0001-Unpaired t-test). The morphometric data related to weight, length and width of rat testis is shown in [Table/ Fig-2].

There was a minimal decrease in the weight and width of the testis in the experiment group in comparison to the control group

S No.	Group	Testis weight (gm)	Testis length (mm)	Testis maximum width (mm)		
1.	Control	0.767±0.22	17.97±0.87	11.34±1.23		
2.	E1a	0.731±0.31	16.37±1.16	11.05±0.56		
3.	E1b	0.701±0.45	16.22±0.65	11.04±0.28		
4.	E2a	0.667±0.66	14.89±1.84	10.58±1.11		
5.	E2b	0.605±3.21	13.99±2.24	10.10±3.43		
[Table/Fig-2]: Morphometric data related to testis following formaldehyde inhalation.						

(p>0.05) however there was a significant progressive reduction in the length of testis (p-value<0.0001) with increasing concentration of formaldehyde exposure.

The histologic appearance of the control group is shown in [Table/Fig-3a,b]. The control group showed normal architecture of seminiferous tubules with sertoli cells, spermatogenic lineage of cells, with minimal connective tissue around tubules. The histological analysis of the experiment group is summarised in [Table/Fig-4]. There was an increased accumulation of lymphocytes in the connective tissue in all the experiment groups. The increased time of exposure in a day (E1a and E2a) was not found to have an adverse impact when compared with the total increase in duration of exposure groups (E1b and E2b). The E1b group showed increased necrosis with minimal peritubular fibrosis in comparison with E1a group. The E2b group presented with no necrosis, but with much increased peritubular fibrosis. Likewise, there was absent spermatogenesis in E2b group whereas E2a group presented with hypospermatogenesis. Apart from these changes, there was sertoli cell crowding and Leydig cell hyperplasia in E2b group. The interstitial cells were normal in all the groups except E2b group which presented with interstitial cell hyperplasia. The microscopic changes are tabulated in [Table/Fig-4].

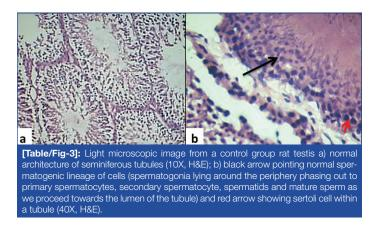

The images of histological changes in the exposure groups are shown in [Table/Fig-5-9]. The significant changes noticed in the microscopic analysis of histological preparation encompasses an inverse relationship between tubular necrosis and peritubular fibrosis, gradual arrest in maturation of sperms from hypospermatogenesis to absent spermatogenesis, sertoli cell crowding, progression of peritubular fibrosis and focal hyperplasia of interstitial cells of Leydig with increasing concentrations and duration of formaldehyde exposure.

Jeyanthi C Gnanadeepam et al., Effects of Formaldehyde on Rat Testis

S No.	Experiment Group	Focal Tubal Necrosis	Peritubular Connective Tissue	Spermatogenesis	Sertoli cells	Interstitial cells of Leydig	
1.	E1a	Minimal focal tubular necrosis	No peritubular fibrosis	Focal tubular atrophy	Sertoli cells normal	Interstitial cells normal	
2.	E1b	Increased focal tubular necrosis	Minimal peritubular fibrosis	Focal tubular atrophy with hypospermatogenesis	Sertoli cells normal	Interstitial cells normal	
3.	E2a	Minimal focal tubular necrosis	Minimal peritubular fibrosis	Focal tubular atrophy with hypospermatogenesis	Sertoli cells normal	Interstitial cells normal	
4.	E2b	No necrosis	Much increased peritubular fibrosis	Absent spermatogenesis	Sertoli cells crowding	Focal hyperplasia	
[Table/Fig-4]: Histologic changes following haematoxylin and eosin staining following formaldehyde exposure.							

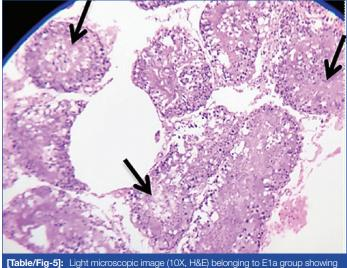

[Table/Fig-5]: Light microscopic image (10X, H&E) belonging to E1a group showing focal tubular necrosis (arrows)

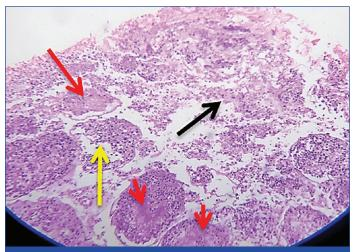

[Table/Fig-6]: Light microscopic image (10X, H&E) belonging to E1b group showing minimal peritubular fibrosis (black arrow), focal tubular necrosis (red arrow) and architectural distortion of seminiferous tubules (yellow arrow).

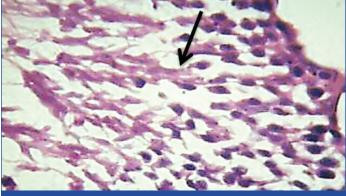

**[Table/Fig-7]:** Light microscopic image (40X, H&E) belonging to E2a group showing a focal atrophied tubule with hypospermatogenesis.

#### DISCUSSION

Formaldehyde is a ubiquitous chemical compound which is recently classified as a potential carcinogen. It has also been

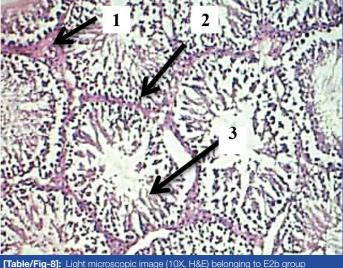

showing: 1) Peritubular fibrosis; 2) Sertoli cell crowding; 3) Absent Spermatogene:

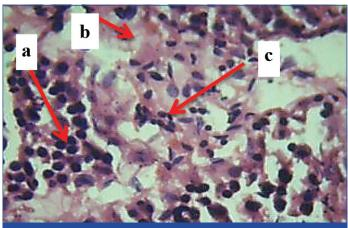

[Table/Fig-9]: 9-Light microscopic image (40X, H&E) belonging to E2b group showing: a) Sertoli cell crowding; b) peritubular fibrosis; c) Interstitial cell hyperplasia.

suspected of causing increased fertility related problems [14]. The severity of damage induced depends on various factors such as level of exposure, individual sensitivity to the compound and genetic variation in metabolism. Hence, an attempt to study the effects of formaldehyde at varying concentrations on one of the male reproductive organ, testis was made in the current study.

The spermatogenesis cycle in *Rattus norvegicus* is around 50 days [15-18]. Hence, the changes in microscopic anatomy of testis following exposure were evaluated at the end of seven weeks (corresponding to the complete spermatogenesis cycle in *Rattus norvegicus*) for groups E1a and E1b. The observation such as hypospermatogenesis (decrease in germ cells) seen in E1b group is similar to a study by Golalipour MJ et al., [19]. In order to analyse the further progression of changes on prolonged exposure, the groups E2a and E2b were evaluated at the end of 12 weeks. There was definite worsening of histological changes including increased peritubular fibrosis and absent spermatogenesis in groups E2a and E2b.

The role of formaldehyde as a potential toxin exerting adverse outcome especially on the male reproductive system has been suspected for a long time [1]. The possible mechanism underlying the reproductive toxicity of formaldehyde is that the compound crosses the blood testis barrier and inflicts injury by increasing the reactive oxygen species thereby depleting the cellular glutathione levels and inducing oxidative stress [20]. Formaldehyde is an electrophile that can react directly with DNA, RNA and proteins and form crosslinks and adducts [21].

The changes in microscopic anatomy in the exposure group include focal tubular necrosis in the initial stages of exposure. With continued exposure hypoplastic germinal epithelium [22] with fewer mature spermatozoa, crowding of sertoli cells and arrest of spermatogenesis which are common features of testicular atrophy [23,24] were observed. Focal hyperplasia of interstitial cells of Leydig was also observed with prolonged exposure which appears to be due to cessation of spermatogenic activity and tubular atrophy [25]. This feature is in contrast to other studies which report decrease in the sertoli cells and Leydig cell population following formaldehyde exposure [26-28]. In conditions with severe depletion or absence of germ cells within the seminiferous tubule, the sertoli cells assume extensive junctional complexes along their contact surface with unusual interdigitations and appear entangled with each other [29]. Likewise, the Leydig cells were found as hyperplastic nodules in conditions of germ cell depletion in a seminiferous epithelium. This apparent increase was probably due to the atrophy of tubules [29]. This study possibly explains 'sertoli cell crowding' and Leydig cell hyperplasia with absent spermatogenesis in E2b group.

There was an increased fibrosis in the peritubular tissue which is also called the tunica (lamina) propria. The E2a and E2b groups expressed increased fibrosis compared to the low dose exposure group. There is evidence that this thickening due to fibrosis of peritubular tissue causes a reduction in the size of seminiferous tubules. This is a normal feature of aging. However, increased fibrosis in tunica propria in earlier stages is usually associated with infertility as a result of decrease in rate of sperm production [30].

The exact underlying molecular changes resulting in sertoli cell crowding and hyperplasia of Leydig cells need to be evaluated. This indicates that further evaluation of the biological mechanisms at the molecular level leading to morphological changes becomes mandatory. Since the study involved euthanasia of rats, only minimum number of rats (n=20) were provided by the Institutional Animal Ethics Committee.

#### LIMITATION

The formaldehyde exposure and the concentration in parts per million was calculated using the conversion formula. The exact concentration in parts per million of formaldehyde in air in real time following formalin solution exposure could not be calculated because of unavailability of the gas chamber with detector tube.

### CONCLUSION

The study showed that exposure of even minimal doses of formaldehyde such as 3 ppm can have an adverse impact on the testis including focal tubular necrosis, peritubular fibrosis, finally leading on to arrest of spermatogenesis. Thus, further evaluation of the underlying mechanism resulting in these changes following formaldehyde exposure becomes necessary.

#### ACKNOWLEDGEMENTS

The authors would like to truly acknowledge Dr. J. Suresh Durai, Professor of Pathology, Tirunelveli Medical College, Tirunelveli, Tamil Nadu and Dr. V. Martina, Assistant Professor of Pathology, Government Kilpauk Medical College, Chennai for their expertise report on the histopathological changes and Dr. Panimathi Ranga Ramanujam, Associate Professor, Department of Biochemistry, Government Kilpauk Medical College, Chennai for her guidance at validating the conversion of milligrams per millilitres to parts per million.

#### REFERENCES

- Moline JM, Golden AL, Bar-Chama N, Smith E, Rauch ME, Chapin RE, et al. Exposure to hazardous substances and male reproductive health: a research framework. Environ Health Perspect. 2000;108(9):803.
- [2] National Institute for Occupational Safety and Health (NIOSH) (1996 National Occupational Research Agenda (NORA). DHHS publication (NIOSH). US Department of Health and Human Services, Cincinnati, 96-115.
- [3] Tang X, Bai Y, Duong A, Smith MT, Li L, Zhang L. Formaldehyde in China: production, consumption, exposure levels, and health effects. Environ Int. 2009;35(8):1210-24.
- [4] Arab MR, Heidari MH, Mashhadi R, Mirzaei R, Jahantigh M. Histological study of the toxic effects of solder fumes on spermatogenesis in rats. Cell J. 2011;13(1):05-10.
- [5] Liteplo RG, Meek ME. Inhaled formaldehyde: exposure estimation, hazard characterization, and exposure-response analysis. J Toxicol Environ Health, Part B. 2003;6(1):85-114.
- [6] Duong A, Steinmaus C, McHale CM, Vaughan CP, Zhang L. Reproductive and developmental toxicity of formaldehyde: a systematic review. Mutat Res. 2011;728(3):118-38.
- [7] Pala M, Ugolini D, Ceppi M, Rizzo F, Maiorana L, Bolognesi C, et al. Occupational exposure to formaldehyde and biological monitoring of Research Institute workers. Cancer Detect Prev. 2008;32(2):121-26.
- [8] Chowdhury AR, Gautam AK, Patel KG, Trivedi HS. Steroidogenic inhibition in testicular tissue of formaldehyde exposed rats. Indian J Physiol Pharmacol. 1992;36(3):162-68.
- [9] Figà-Talamanca I. Occupational risk factors and reproductive health of women. Occup Med (London). 2006;56(8):521-31.
- [10] Boguski TK. Understanding Units of Measurement. Center for Hazardous Substance Research. 2006;2(6):01-02.
- [11] Kaden DA, Mandlin C, Nielson GD, et al. Formaldehyde. In: WHO Guidelines for Indoor Air Quality: Selected Pollutants. Geneva: World Health Organisation. 2010. 03.
- [12] Heck HD, Chin TY, Schmitz MC. Distribution of [14C] formaldehyde in rats after inhalation exposure. In: Gibson JE. (ed.) Formaldehyde toxicity. Washington DC: Hemisphere Publishing Corporation; 1983. pp. 26-37.
- [13] Rietbrock N. Formaldehyde oxidation in the rat. Naunyn-Schmiedeberg's Arch Pharmacol. 1965;251:189-90.
- [14] The National Institute for Occupational Safety and Health. Reproductive Health and the work place. Available from: https://www.cdc.gov/niosh/topics/repro/ formaldehyde.html [Accessed 20<sup>th</sup> April 2017].
- [15] Leblond CP, Clermont Y. Definition of the stages of the cycle of the seminiferous epithelium in the rat. Annals of the New York Academy of Sciences. 1952;55(1):548-73.
- [16] França LR, Cardoso FM. Duration of spermatogenesis and sperm transit time through the epididymis in the Piau boar. Tissue and Cell. 1998;30(5):573-82.
- [17] Hess RA, de Franca LR. Spermatogenesis and cycle of the seminiferous epithelium. In: Molecular mechanisms in spermatogenesis. Newyork: Springer; 2009. pp. 1-15.
- [18] Richard Sadlier. Reproduction of Vertebrates. In: Chapter 5. Mammals. Massachusets: Academic Press; 1973. pp.124.
- [19] Golalipour MJ, Azarhoush R, Ghafari S, Gharravi AM, Fazeli SA, Davarian A. Formaldehyde exposure induces histopathological and morphometric changes in the rat testis. Folia Morphologica. 2007;66(3):167-71.
- [20] Vosoughi S, Khavanin A, Salehnia M, Mahabadi HA, Shahverdi A, Esmaeili V. Adverse effects of formaldehyde vapor on mouse sperm parameters and testicular tissue. Int J Fertil Steril. 2013;6(4):250.
- [21] Kawanishi M, Matsuda T, Yagi T. Genotoxicity of formaldehyde: molecular basis of DNA damage and mutation. Front Environ Sci. 2014;2(36):01-08.
- [22] Razi M, Malekinejad H, Sayrafi R, Hosseinchi MR, Feyzi S, Moshtagion SM, et al. Adverse effects of long-time exposure to formaldehyde vapour on testicular tissue and sperm parameters in rats. Vet Res Forum. 2013;4(4):213.
- [23] Ivan Damjanov, James Linder. Anderson's pathology. Tenth edition. Vol II. Missouri: Elsevier; 2009. pp.2177.
- [24] Kumar V, Abbas A, Aster J. Robbins and Cotran-Pathologic basis of disease. 9<sup>th</sup> edition. Gurgaon: RELX India Private Ltd; 2015. pp. 973.
- [25] Naughton CK, Nadler RB, Basler JW, Humphrey PA. Leydig cell hyperplasia. Br J Urol. 1998;81:282-89.
- [26] Shah BM, Vachharajani KD, Chinoy NJ, Chowdhary RA. Formaldehyde-induced changes in testicular tissues of rats. J Reprod Biol Comp Endocrinol. 1987;7:42-52.
- [27] Zhou DX, Qiu SD, Zhang J, Wang ZY. Reproductive toxicity of formaldehyde to adult male rats and the functional mechanism concerned. Journal of Sichuan University. Medical science edition. 2006;37(4):566-69.
- [28] Sarsılmaz M, Özen OA, Akpolat N, Kuş, Songur A. The histopathologic effects of inhaled formaldehyde on leydig cells of the rats in subacute period. Firat Uni J Health Sci. 1999;13(1):37-40.

#### www.jcdr.net

Jeyanthi C Gnanadeepam et al., Effects of Formaldehyde on Rat Testis

- [29] Chemes HE, Dym M, Fawcett DW, Javadpour N, Sherins RJ. Patho-physiological observations of Sertoli cells in patients with germinal aplasia or severe germ cell depletion. Ultrastructural findings and hormone levels. Biol Reprod. 1977;17(1):108-23.
- [30] Pawlina W. Histology-A Text and Atlas. 7th ed. Philadelphia: Wolters Kluwer Health; 2016. pp. 794.

#### PARTICULARS OF CONTRIBUTORS:

- Associate Professor, Department of Anatomy, Government Kilpauk Medical College, Chennai, Tamil Nadu, India.
  Assistant Professor, Department of Anatomy, Government Kilpauk Medical College, Chennai, Tamil Nadu, India.
  Assistant Professor, Department of Anatomy, Government Kilpauk Medical College, Chennai, Tamil Nadu, India.
- 4. Associate Professor, Department of Anatomy, Government Kilpauk Medical College, Chennai, Tamil Nadu, India.

#### NAME, ADDRESS, E-MAIL ID OF THE CORRESPONDING AUTHOR:

Dr. Anjana Thamanan Sowdamman Rajavel,

Assistant Professor, Department of Anatomy, Government Kilpauk Medical College, Chennai-600010, Tamil Nadu, India. E-mail: tsranjana@gmail.com

#### FINANCIAL OR OTHER COMPETING INTERESTS: None.

Date of Submission: Mar 27, 2018 Date of Peer Review: Apr 10, 2018 Date of Acceptance: Jun 08, 2018 Date of Publishing: Jul 01, 2018